

# International Journal of Research in Engineering and Innovation (IJREI)

journal home page: http://www.ijrei.com

ISSN (Online): 2456-6934



#### **REVIEW ARTICLE**

### Breast implant imaging by ultrasound and MRI (Magnetic Resonance imaging)

#### Rasha Saad Mahmood Aldoury

Alsalam University College, Baghdad, Iraq.

#### Article Information

Received: 02 February 2022 Revised: 05 March 2022 Accepted: 10 March 2022 Available online: 20 March 2022

#### Keywords:

Magnetic resonance imaging Breast implant ultrasonography Mammography Tomography

#### **Abstract**

This proportion of females who get breast augmentation is rapidly expanding. Like a result, a radiologist's knowledge of the typical or aberrant radiological presentations of prevalent breast implants is critical. Mammography, Ultrasonography, or MRI are used to assess implant durability, identify disorders of the device as well as its accompanying capsules, and diagnose mammary diseases unconnected to implantation. Through its great accuracy or precision for identifying implant disintegration, magnetic resonance imaging of silicone breast augmentation is the best trustworthy method for determining prosthetic health. An ultimate goal of scanning breast implants, regardless of the computed tomography utilized, is to offer meaningful information regarding implantation viability, identify implantation malfunctions, or diagnose breast diseases unconnected to the augmentations, like cancers.

#### 1. Introduction

Breast implants are increasingly being used for aesthetic breast enlargement, reconstructive following surgery, and rectification of congenital malformations. One of most common reason for surgical placement is implantation rupture. Implant fissures may be caused by a variety of factors, although the majority of them have no visible physical cause and can happen in asymptomatic individuals. The majority of implant ruptures happen between 10 and 15 years after implantation [1]. The risk of transplant rupture grows with implanted aging; the typical rate is around 2 implanted fissures per 100 augmentations, with such a 98% as well as 83–85 % chance of remaining whole following Five to Ten years of insertion, correspondingly.

Clinical diagnosis is challenging since it is dependent exclusively on generic symptoms like perceptible lesions, asymmetries, or pain. Throughout rare circumstances, free silicone from ruptured implants have travelled to other parts of the body, causing health problems. Reconstructive surgery rupture may be diagnosed during a medical exam if the implantation rupture is followed by such a deterioration of chest form [2]. Medical assessment, on the other hand, may overlook reconstructive surgery rupture that occurs over time without loss of volume or misshapenness. Overall presence or chest discomfort during an implantation clinical assessment is an important predictors of rupture, while the omission of discomfort doesn't really rule out rupture. The most prevalent symptoms of breast enhancement rupture, according to Tark et al. is contouring distortion (44 %), following by deformations (20 %), masses morphologies (17 %), discomfort (13 %), or inflammatory (3 %). Physical exam, on the other hand, fails to identify implantation separation in much more than half of the instances.

Whenever specific clinical criteria occur, magnetic resonance imaging (MRI) of the chest may be a valuable supplement to radiography or ultrasounds. Production as well as therapeutic interventions strategic plan, assessing perceptible general

Corresponding author: Rasha Saad Mahmood Aldoury Email Address: rasha.s.mahmod@alsalam.edu.iq https://doi.org/10.36037/IJREI.2022.6205

public inside the silicone supplemented chest, detecting reoccurring cancer inside the following therapeutic chest, trying from recognize a medically or mammographically occult main tumor in the physician displaying with apical cancer, assessing the reaction to chemotherapeutics, vetting in "high risk" ladies such as it these who are optimistic for BRCA1 as well as BRCA2, or assessing cases of indeterminate. 1-4 An ongoing worldwide multi-institutional investigation might result in uniform clinical manifestations for screening Mammography or standardized interpretive standards for MR imaging of a mammary [3]. MRI of the chest has been explored like a screening tool for some clinical reasons, despite the lack of data to justify it as a regular testing technique. This report analyzes these clinical significance, explains the sensitivity or accuracy of breast MRI, also points out some if the limits with breast MRI.

#### 2. Characteristics of radiography

#### 2.1 Mammography

Mammography is a type of clinical scanning which involves using a low-dose x-ray device to see into the breasts. A mammography, often known as a mammogram, is a kind of radiography test that helps females discover or diagnose breast illnesses effectively.

An x-ray examination aids clinicians in the diagnosis or treatment of medical disorders. It uses a little amount of radiation exposure to create images of the interior of your body [4]. X-rays are the greatest common or earliest kind of diagnostic imaging.

The following are three recent mammography advancements:

- Mammography (digital);
- Computer-aided detection
- Tomosynthesis of the breast

#### 2.2 Ultrasound (USG)

Breast implants are evaluated using ultrasonography to determine their shape, morphology, contents, or inter implantation tissue or upper arms. The implant's transversal to longitudinally proportion is determined, as well as the envelope's fine bumpiness (circular creases), its implanted lumen's uniformity, including symptoms of loose silicone or silicone granulomas in the axillae as well as mammary tissues are examined. The picture of saline or silicone transplants on USG is comparable [5-6]. These have an acoustical appearance and are encased in a longitudinal hyperechoic shell [Figure 1]. Inside the implantation, low-level reflections can be observed. An untrained translator might misinterpret reverb artefacts visible proximally or reflections generated while behind implantation with implanted durability degradation. An implantation shell might be viewed as a solitary and double hyperechoic line. The fibrous capsules may be seen like parallel hyperechoic lines just below the implant's interface. Tapered echogenic streaks with or without minimum intermediate fluid can be viewed as typical membrane oscillations.

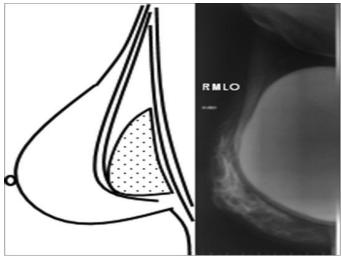

Figure 1: The retropectoral silicone breast implantation is shown schematically also on a mammography. Inside the illustration, one pectoralis muscular covers the implantation. The pectoralis major muscles may be observed posterior to the implants in the right mediolateral oblique (MLO) image.

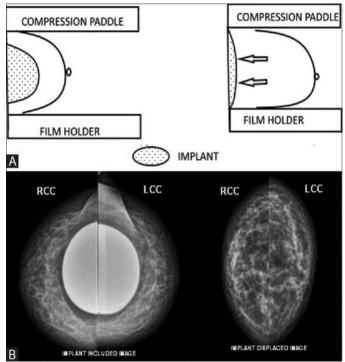

Figure 2 (A and B): Schematic diagram showing Eklund technique (A). The displacement technique introduced by Eklund to facilitate mammography in women with implants allows slightly more tissue to be visualized with displacement (arrows) (on the left) than with standard compression mammography (on the right). Bilateral craniocaudal (CC) views showing implant included and implant displaced images (B)

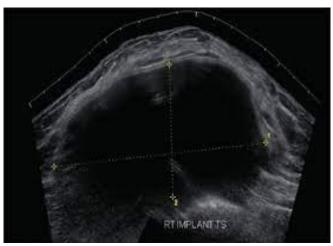

Figure 3: An ellipsoid form of the implantation with an anterior convex form of the anterior or posterior borders of an implantation is seen in this ultrasonography picture (expanded field - of - view) of a lady with an undamaged implantation.

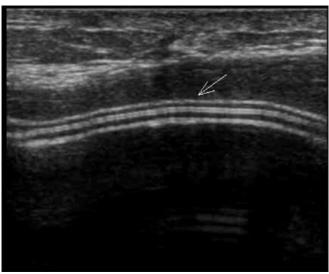

Figure 4: A female's implantation is intact in this transversal ultrasonography scan. The implanted shells or fibrous capsules are visible as parallel hyperechoic streaks to show the normal shape of the implantation (arrowed)

#### 2.3 Some common uses of Ultrasound

Ultrasonography is a word utilized to represent sounds with frequencies more than 20 000 Hertz (Hz), which is beyond the spectrum of humans hearing. Therapeutic ultrasonography typically uses frequencies of 1–30 megahertz (MHz). Therapeutic ultrasound scanning is based on a nonconstruction of detailed pictures of inside body systems using computerized evaluation of reflecting ultrasonic vibrations. Because the wavelength is negatively correlated to a frequency, emission spectra provide more clarity [7-8]. High frequencies, on the other hand, have a lower depths of penetrating due to its increased absorption (signal strength decrease) within tissues. As a result, various frequency bands

are employed for different parts of the body while examining them:

3–5 MHz for abdominal areas 5–10 MHz for small and superficial parts 10–30 MHz for the skin or the eyes.

#### 3. Evaluation of Breast Implants

Regardless of that fact that magnetic resonance imaging was the gold standard for detecting reconstructive surgery rupture, ultrasonic imaging remains the favored first examination in According to Sisti et al. ultrasonography or magnetic resonance imaging had about 87 % agreement, but imaging indicators or results upon explication are closely related. According to Bengtson and Eaves, high-resolution ultrasonography conducted by a surgeon correctly detected implantation state and corresponded well with radiologistprovided ultrasonography, magnetic resonance, or operative results [9]. Ultrasonography has benefits in both screening and diagnosis of mammary implants core rupture due to its lower cost, accessibility, or fluid real-time viewing. Employed ultrasonography to assess postoperatively rotations of curved breast augmentation and discovered that it is far more prevalent than initially thought, with 42 % of cases experiencing it. Women often come for follow-up appointments with complaints of mammary discomfort. Following operation, there's really typically no evidence of a particular injury [10-11]. For most cases, a clinical assessment is uneventful. The surgeon assured the patients that perhaps this discomfort is most probably due to a capsules rupture. An ultrasonic exam inside the office reveals that the implantation is healthy. Such assessment, that the woman could see for themselves, serves to assuage their fears that the ache could be caused by anything else. Females may emerge with such a dense breast abnormality like a cause for worry. This crease may be palpable in skinny people and evident on an ultrasound scan. It's possible to verify implantation collapse [12]. Silicon reconstructive surgery failure has reportedly diagnosed by magnetic resonance imaging (MRI), radiography, ultrasonography (US), or, in rare cases, computed tomography (CT). Every approach has its own set of advantages or disadvantages, which might also influence which approach is best for a given patient. When diagnose anomalies, it is necessary to be knowledgeable including either usual or unusual results of implantation. There are many number of variables that might determine the scanning approach must be utilized to assess the health of silicone breast augmentation in a specific patient. This same expense of the investigation, the accessibility of an imaging method, the expert knowledge of the radiologist performance as well as analyzing the research, as well as any prospective potential side effects or constraints of the service user which would preclude the use of a particular imaging method are all variables to consider [13]. Understanding that implants the individual has may also assist predict the sort of scanning results to anticipate in the event of a breach. Due to the manufacturing method as well as overall

consistency of the silicone gel, each type of silicone gel-filled implants exhibits somewhat distinct imaging results for internal fixation.

Surgical insertion of different kinds of implants or the modelling of endogenous pedicle patches can be used in reconstructive surgery. Breast implants may be classified into five eras based on technological evolution throughout time, as per the research. The continuous viscosity silicon fluid is used in subsequent generations of silicone breast implants [14]. As contrast to previous versions, these implantations will seldom have a completely deflated implanted casing like a consequence of such a characteristic. Furthermore, the majority of them experience silicon migrating or gel incontinence. Breast augmentation with rough or completely smoother interfaces became available inside the 3rd or 4th implantation decades (Fig.5), but capsular contracture appears to be uncommon in females who have had recent times of breast augmentation [15-16]. All the implants discussed in this section are silicone breast implants, include single-lumen inserts (which are the most popular) and double-lumen implantable devices (that are less frequent). The single canal of silicone gel is defined by a multilayered shell, whereas double-lumen implantation contains a set volume of saline and silicone, or even a predetermined outer lumen generally loaded with silicone or an interior canal which may be enlarged as needed with saline (opposite double-lumen).

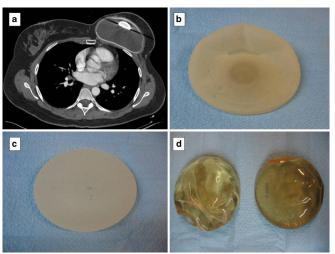

Figure 5: Different implant types. a and b Breast tissue expander with metallic component visualised by computed tomography scan. Silicone gel implants with textured surface (c) and with smooth surface (d)

#### 3.1 Method for classifying breast implants

The Dow Corning investigational single-lumen silicone gelfilled implant was the only design available in one dimension at the time. Dow Corning as well as other makers thereafter produced a variety of implantation kinds, styles, or dimensions. There is currently no entire documented inventory of breast implants that we are familiar of. Braley offered a short history of breast augmentation. [17-18] Snyder also detailed the designs or dimensions of implantation present at the moment. Gerow and Baker updated similar findings respectively. Elbaz as well as Ohana drew or discussed a variety of implantation that have been accessible [19]. Numerous implantation kinds can be analyzed in terms on their characterization, MR imaging appearance, or mammographic visual appeal but categorization has not been resolved.

Having originally explained 11 breast implant varieties with the single-lumen silicone gel-filled type remaining the most popular. Shell thickness, technique and position of patches, shells labeling, kind and "thickness" of silicone gel, contour, dimension, and technique of attachment or alignment have all changed throughout the decades for most implantation kinds or designs.

Single-lumen silicone or saline implantation, grooved inverted implants, double-lumen and double-lumen augmentations, tissues compressors, or stacking implantable devices are all utilised nowadays. The subscapularis muscles may be implanted either superficially (subglandular or retromammary), profoundly (retropectoral, submuscular, subjectoral). Combination implantation (for example, dualplane mammoplasty) have subsequently been employed with various levels of functionality, wherein the top half of the implantation is buried behind the subscapularis muscles whereas the bottom portion is visible. Prior to Magnetic resonance analysis, it is critical to just be acquainted about the child's implants. Saline implantation rupture is easily visible on physical exam that does not need radiology [20-21]. Tissue compressors are commonly regarded as an MRI adverse reactions. Several injectable sites are not MRI appropriate, therefore investigations have revealed issues regarding dislodgment or artefact. Silicone elastomer makes up the exterior silicon coating of breast augmentation. Inside a procedure known as encapsulating, the casing triggers a hostile body 's response with in breasts, culminating in the creation of a ligamentum. Ligamentous atrophied muscles, silicone granulation development, gel bleed, or rupture are the most common silicon implanted complications [22]. That likelihood of an implantation rupturing is related to its duration or negatively proportionate to its layer thickness. Overall average lifetime of an implantation is 10.8 decades. Because minimize such issues, many implant variations or kinds have been created throughout history. Double-lumen implantation, whereby an internal silicone element is generally encircled with an expanding saline element (even though some doublelumen implantation is silicone/silicone), inverted double lumen augmentations, or stacking augmentations all have clinical or possible risks. The rate of tissue rigidity is less with celts implantation, although the prevalence of rupture is greater [23]. For medical care, 1st-generation transplants are uncommon. 2nd - and 3rd-generation implants continued to be used in practise despite their significant danger of failure. Inside the 4th- or 5th implantation is developed to lessen implant problems, mostly by changes inside the gel content or

shells construction. Too far, we've identified approximately 240 breast implant designs from only American manufacturers. Although numerous implantation of a single type from a given supplier progressed into various versions throughout the decades, the real figure of designs is much higher [24]. Furthermore, the "specific" implantation type itself is varied. These implantations might be made of saline, silicone, or even a mix of the two. These are available in a range of shapes and sizes, including:

- single-lumen gel: silicone gel-filled
- single-lumen adjustable: silicone gel-filled, to which can be added a variable amount of saline at the time of placement

- saline-filled, dextran-filled, PVP-filled: dextran-filled (some early implants), PVP-filled (Bioplasty), and the rest saline-filled
- standard double-lumen: silicone gel inner lumen, saline outer lumen
- reverse double-lumen: saline inner lumen, silicone gel outer lumen
- reverse-adjustable double-lumen: silicone gel inner and outer lumens, variable amount of saline added to inner lumen at the time of placement
- gel-gel double-lumen: silicone gel inner and outer lumens
- triple-lumen: silicone gel inner and middle lumens, saline outer lumen

Table	1.	Tyne	of hre	ast imp	lante
rame	Ι.	i vne	oi nie	asi imi	uarus

S.	Implant type	Description	No. of	No. of	Percentage
No.		_	patients	implants	of implants
1	Single-leumen gel	Silicone gel- filled	3.449	7.935	79.62
2	Single leumen adjustable	Silicone gel-filled, to which can be added a variable amount of saline at time of placement	40	85	0.85
3	Saline filled dextran-filled	Dextran-filled (some early implants), PVP-filled (Bioplasty), and the rest saline-filled	310	621	6.23
4	Standard double-lumen	Silicone gel inner lumen, silicone get outer lumen	530	1.108	11.12
5	Reverse double lumen	Salina inner lumen, silicone get outer lumen	27	48	0.48
6	Reverse-adjustable PVP-filled	Silicone gel inner and outer lumens, variable amount of salina added to inner lumen at time of placement	15	22	0.22
7	Gel-gel double lumen	Silicone gel inner and outer lumens	4	5	0.05
8	Triple lumen	Silicone gel inner and middle lumens, salina outer lumen	26	42	0.42
9	Double-lumen Cavon "cast gel"	Cohesive silicone gel, no shell	7	15	0.15
10	Custom	Nonstandard implant type ,size, shape, fill (individualize	10	13	0.13
11	Soft pectus	Solid silicon elastomer pectoralis muscles replacement implant	4	5	0.05

This same figures presented above are for all current and previous implantation that either of the UCSD patient populations have already had, whether or not MR scanning was conducted on individuals. Unless no further data was provided. devices are classed as single-lumen silicone gel-filled implantation, which might have resulted in a somewhat greater proportion of this kind than was really the situation [25]. These proportions mentioned here may fluctuate for other clinics, or they could change in the future based just on kinds of implants accessible. References has been used to create this list, which was edited or altered. Overall majority of saline-filled implants, tissues compressors, or elastic - perfectly plastic are single-lumen, as were indeed both of a dextran-filled implants they were aware about it under those subcategories. Nevertheless, "follow up" tissues compressors, which may be conceived of it as getting multiple externally linked apertures. were recently developed [26-27]. Those kind includes customized implantation that are merely minor variants of some other kind, like particularly understocked circular singlelumen implantation. This customized implantation category is intended for implantation that are uniquely formed, maybe with bespoke fastening, include a sponge, and so on. Unless they have been clearly recognised to just be Category, sponge's implantation is classed as Kind. That's the overall group of individuals that have or have had the 9,966 implantation, not the aggregate of the previous column. Each item in the columns below represents the amount of individuals that have or had the specific device. Although individuals can have had multiple types of implants, the statistics might intersect. During routine breast radiography practise, breast augmentation is becoming more prevalent.

#### 3.2 Location

Silicone implants can be put in front of the pectoral muscle but behind the mammary glands:

- Sub glandular
- Sub mammary
- Retro glandular
- Retro mammary

The second kind of breast augmentation is sub pectoral or retro pectoral, which is placed is behind lateral aspect. An implants might well be inserted beneath the subscapularis muscle in females that have augmentations following surgery. An implant as well as a twisted latissimus dorsi muscles might well potentially be used for augmenting (so-called LADO-FLAP).

#### 3.3 Surgical access

These are a variety of laparoscopic accessibility methods for inserting a breast augmentation. Overall size, kind, or placement of an implantation all play a role in accessibility determination. Moreover, the condition of a epidermis, the amount of leftover breast, as well as the patient's bodily facticity all impact the surgical approach chosen [28]. Previous breast reduction surgery or abnormalities (such as Poles condition) restrict the alternatives available. These following are the most common methods of connectivity:

- Inframammary (Most Common)
- Periareolar
- Trans axillary
- Trans umbilical

#### 3.4 Complications

- Breast implant rupture
- Breast implant collapse: this was more common in saline implants, although it's also a sort of ruptur.
- Breast implant herniation
- Capsular contracture:
  - ✓ The capsules compresses, rendering it tough to palpate the implantation or perhaps causing discomfort.
  - ✓ Regarded as one of the most prevalent problems
- Implant-Associated Hematoma
- Infection
- Breast Implant Failure
- breast implant-associated anaplastic large cell lymphoma (rare)

#### 3.5 Adverse effects

This motion of ultrasound has the potential to harm material. Delamination, direct mechanical injury to cells caused by speeding, particulate mobility in liquid (dynamic streams), and nanoparticle or cellular agglomeration are part of the nonimpacts. As throughout deformation portion of an acoustic source, buzzing causes holes, or bursts, to develop in a genetic system. Static elevation could cause such droplets to expand or rupture even during the within compressed air phases29-30]. First at ultrasonic frequencies utilized in diagnostic imaging, that danger of cavities seems modest. Medical ultrasonography is always used with extremely brief impulses. However, since extremely tiny vapors might act as cleavage health centers, the recent development of microspheres imaging techniques had reignited interest within those phenomena. Immediate physical disruption to cellular layers, extreme heat, and the free radical production are all possibilities. Nonetheless, the International Association for Ultrasonography in Medical and Biology's Council on Ultrasonic Security also claimed that neither detrimental biochemical consequences could be seen in the enormous studies conducted to far. A mechanics scale has already been developed to assess the comparative danger of undesirable biology consequences while in a doppler associated with dynamic sonography factors. ultrasonography instrument calculates such indicator in instantaneously so as our supervisor is aware of possible risks [31]. The creation of temperature in organisms is a significant major bottleneck with the use of sonography for clinical techniques. The warming trend in muscle is determined by the amount of ultrasonic radiation transferred and the quantity with which it happens. As a result, permanent ultrasonic transmitters (transmitter fixed, e.g. Doppler, TM-mode) consume more radiation as skimming techniques (transducer moved during examination, e.g. B-scan). Circulation also reduces the heat impact, particularly in the circulation. Overexposure to ultrasonography, specifically through extended Diagnostic tests, is highly harmful to the fetus [32-33]. The thermal index (TI) is just an authentic monitor showing represents the highest rate of warming which might develop inside a material throughout an echocardiogram. The proper number to be using is stated as follows, according on the technique had been using:

- TIS for overlying material (e.g., the pituitary gland or the cornea); might be utilized for endoscope ultrasonography.
- TIC for superficial and shallow periosteum fragments (for example, a cerebral check via the cranium);

Inside this ultrasonic beam, TIB stands for bone cells (e.g., examination of a fetus). Subcommittee on Ultrasonography Protection of the International Federation for Radiology in Biomedical research considers radiation that raises the thermometer with far less over 1 degree Celsius further than the natural bodily threshold around 370C to be risk-free [34]. For any further information, read the Safeguarding paragraph in Second edition of such a handbook.

#### 3.6 Benefits

- The majority of ultrasonography examination are harmless (no needles or injections).
- An ultrasonographic inspection might well be unpleasant for a short time, but it ought never be unpleasant.
- Ultrasonic is more accessible, simple when using, and inexpensive than several additional diagnostic technologies.
- Echocardiography is a non-radioactive procedure that is exceedingly safe.
- Imaging technique gives a detailed overview of mucous membranes that are difficult to see on x-rays.
- Sonography is immediately accessible.
- Computed tomography may assist identify abnormalities among individuals having thick chests, making it a valuable resource for directing nonsurgical treatments like surgical instruments and liquid evacuation.
- Ultrasonic must being used to recognize and analyze a physical abnormality that would be hard to comprehend using mammograms alone.

- Specialists may use ultrasonography to identify whether a symptomatic problem is caused by healthy tissue (including fat parenchyma) or innocuous lumps.
- A mammography is used in conjunction alongside ultrasonography among majority individuals between the ages of 30.
- For females under the age 30, an echocardiogram may indeed typically decide but regardless or not that such particular region of significance requires a surgery.

#### 3.7 Risks

- Individuals are not recognized to be harmed by diagnosing ultrasonography.
- A mammographic exam board evaluation might proceed to further treatments other than an adopt ultrasonography, evacuation, or surgery. Almost all of the spots that were first assumed toward being malignant turned out to have been non-cancerous (false positives).

#### 4. MRI (Magnetic Resonance imaging)

With supplement both to aesthetic plastic injections, aesthetic treatments are being used with roughly 69,000 of the 96,000 results in the development liposuction surgeries performed in2013. Mostly in entire United States, roughly 80% of silicon injections were used for enhancement while 20% are used for reconstructive. substituting potentially dangerous techniques such as injecting manufacturing adhesive and paraffin directly through into shoulders. Even though continuous injections have been used for generations, it has been associated with problems such as polyurethane granulation development and embolism [35-36]. The elastomeric liquid became wrapped in a synthetic rubber shell with both the advancement of mammary augmentation. Unfortunately, the early transplants had a significant damage accumulation decade afterwards implantation and had been considered of becoming linked to collagenous problems. The US Food and Drug Administration (FDA) has placed restrictions on the use of mammary enhancements inside this United States. Breast augmentation seems to be the most facial rejuvenation treatment done in the US. Until a year 2000Mostly in American Kingdom, between 200,000 and 300,000 ornamental breast enhancement surgeries were done each year, including around 210,000 rubber implanted treatments conducted in 2013. Following advancements in engineering and the discovery that saline implantation has really no link to soft ligament disorders, Disturbance normally happens without warning as well as being usually painless whether when was a deformation mostly in mammary or hydrogel diffusion from afar [37]. Magnetic resonance imaging (MRI) offers good geographic differences and commonalities between both the prostheses and healthy mammary gland, as well as accuracy and precision in the diagnosis of typical problems, thanks to a variety of protocols. When it comes to identifying plastic implanted breakage, neuroimaging has been the best technique. Only a physical diagnosis may detect nearly 50% of bursting. Transplant breakage occurs often its 10 to 15 years postsurgical and rises increasing maturity; the typical frequency is around 2 malfunctions every 100 Osseo integration, with unbroken rates reaching 98 % during 5 years as well as 83 % to 85 % at 10 years. Like the result, this same FDA released guidance in 2006 recommending utility of such magnetic Resonance imaging (MRI) as a diagnostic instrument for graft rejection. Silica liposuction breakage has really reportedly diagnosed by magnetic resonance imaging (MRI), mammograms. ultrasounds (US), and, in certain cases, computed tomography (CT). Each approach does have its own advantages and disadvantages, that might influence which methodology is best for a certain patient. It's really critical toward being knowledgeable between equally conventional and anomalous implanted results in order to diagnose problems [38]. There seem to being many numbers of variables that might determine whichever scanning approach must be utilized to assess the durability of plastic mammary augmentation in such a single session. Overall expense of the assessment, this same existence for any computed tomography, such experience of technician conducting or analyzing the research, as well as any possible contraindicated or limits of the subject that might preclude the usage on a certain imaging modality are all considerations to consider.

In addition, recognizing which implantation an individual gets might assist define the sort of radiological results to anticipate in the event of a breach. Because of the manufacture and the consistency of the petroleum jelly, each kind of hydrogen alginate implantation seems to have distinct test results for internal fixation.

Mammary reconstructive surgery is now in highly popular, with the most common reasons comprising rehabilitation after surgery, rectification of hereditary anomalies, and aesthetic enlargement. With both the advancement of operative procedures and therapeutic alternatives, the mammary radiologists have unique issues including determining the kind of implanted, diagnosing fixed prosthesis consequences, particularly diagnosing but also monitoring other sexual disorders which including carcinoma [39-40]. The radiological characteristics of regularly administered silicone implants, as well as issues related towards the implant materials, are shown in this section. Finally, we discuss how magnetic resonance imaging (MRI) may be used to detect for and diagnose transplant problems. Mammary augmentation is available for both aesthetic and rehabilitative reasons. Simultaneous breast enlargement in the existence of biological abnormalities, while also or unilateral prostheses treating mammary aplasia or imbalance, fall under first type. The middle group covers any nipple enhancement surgeries performed after a cancer-related quadrantectomy or carcinoma. Approximately 70-80% most instances, liposuction was also performed mainly aesthetic objectives, whereas 20-30% can be utilized for therapeutic objectives [41]. Medical experts can choose from over 240 prosthetic modeling techniques that reflect differences

(morphological, slightly curved, saxophone), magnitude, configuration (number of lamellae), ground of the silicone rubber elastomeric shell (sleek or contoured), but rather reinforcement phase (polyurethane foam or lotion, sodium chloride, canola oil) to meet the various requirements of purely aesthetic or cosmetic surgery methodology. Deformation, movement, or indeed rupture of boob jobs are the most common reasons for tumor excision or replacement. Implant rupture is usually asymptomatic, with the free silicone staying inside the fibrous tissue enclosing the implanted; inside this instance, the breach is identified as a result of basal - like breast inspection [42]. Medical abnormalities in the afflicted mammary frequently prompt concern of implantation ventricular septal defect or rupture, and patients are related expenses for treatment even if there are no obvious radiological symptoms of bursting. Installation breakage is generally asymptomatic, with both the liberated rubber staying inside the ligamentum that protects the implanted; throughout this scenario, the break is identified as just an unexpected discovery during regular mammary self - assessment. Medical improvements in the afflicted bosom commonly prompt speculation of implantation ventricular septal defect or separation, and sufferers may pay short - term obligations for removal since there are no obvious diagnostic symptoms of breakdown. Magnetic resonance imagines (MRI) microscopy could really also be used to confirm a mammographic, some using, and pharmacological (generally self-reported by the patient) presumption of augmentation bursting or even to evaluate the situation of mammary prostheses who had also been in about every 10 years, a formulation which is far preferable to chest radiography and echocardiogram throughout the above context mainly attributed toward its diagnostic accuracy selectivity. Nevertheless, the MR investigation usually tries to show definitive symptoms of breakage, leaving rather doubt.

Table 2: MR, magnetic resonance; Group 1, normal implants; Group 2, implants with alterations caused by wear and tear without clear signs of rupture; Group 3, implants with obvious intracapsular and/or extracapsular rupture; Extracapsular rupture, siliconomas

or seromas						
Group	MR imaging findings (157	n				
	implants)					
Group 1	Negative	33				
Group 2	Isolated fibrosis	9				
	Isolated coarctation	1				
Group 3	Intracapsular rupture Isolated	96				
	extracapsular rupture Intra-	3				
	/extracapsular rupture	15				
Extracapsular	Siliconomas	11				
rupture						
(n=18)	Seromas	7				

The goal of the research would have been to determine the frequency as well as relevance of various symptoms of implantation bursting observed on MRI imaging (detection reliability of the modalities) through examining the status of

resected prosthetics following capsules surgical excision or incision with collaboration experienced cosmetic surgeons.

#### 5. Magnetic resonance imaging findings:

#### 5.1 Breast MRI

It is most accurate method for detecting augmentation breakdown. When the indicator is simply for all of these purposes, differentiation is seldom required. The components of the implantation remain trapped by the connective scarring in such an arthroscopic fracture, but the shells seem flattened. It shows as a line of symmetry to the compartment whenever slightly compressed, which is known as the subarachnoid space lining indication [43]. This emerges like a series of dashes whenever severely compressed, known as the linguine sign. The emergence of material over both edges of circumferential folding was known as the "keyhole sign," "noose sign," or "teardrop sign," and it may indicate an implantation breakdown.

MRI may be capable of distinguishing amongst radially folding and true explodes with the help of multi-planar scanning. Excess plastic, independent from implantation, having spread outside the augmentation encapsulation through into shoulder or upper limbs, indicating a major extra medullary fracture. In the STIR sequencing, free rubber exhibits a higher signature, but not in the T1 weighed fat suppression succession [44]. By employing rubber or liquid alone sequencing, non-contrast MRI might well be free to differentiate amongst plastic and brine implantation. The lettuce oil indication also was recorded in a twin channel implantation break when the saltwater and polyurethane have mixed, even though that is non-specific by itself.

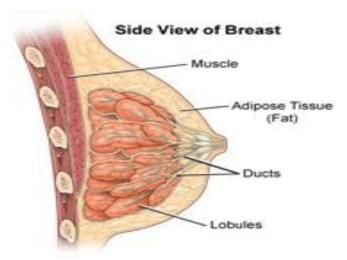

Figure 6: Side view of Breast

The Imaging system is just a big, cylinder (tube-shaped) equipment which surrounds the individual with a superconducting magnet. The normal orientation of hydrogen bond in the organism is altered either by magnetosphere and

radiofrequency. The movement of water molecules would then be employed to create a multiple (2D) picture of something like a biological system and function using technology. More information may be gathered by obtaining cross-sectional views. Radioactive is not used in MRI.

#### 5.2 Materials and methods

Out from a maximum of 2,243 mammary MR scanning, researchers evaluated 253 instances of individuals whom might very well having MRI assessment of augmentation over a timeframe. All of the participants had especially when it comes diverse clinical tests based on their age. Following that, all suspected cases implantation rupture based on clinical evaluation or a category echocardiogram (magnetic resonance imaging MRI or ultrasound), including those with implantation for more than 10 years, were recommended for mammary MRI neuroimaging. The patients' ages varied from 24 to 72, with a mean of 46. Individuals who had a significant MRI diagnostic scan and a hypothesized cases burst on clinical and sonographic examination were recommended for operation [45-46]. The Institute of Cosmetic Procedures, in which the clients receive the operation, supplied information about the retrieved prostheses. Following three months of assessment, operations were undertaken. Participants receiving with that other facility's diagnostic, radiographic, and MR indications of implantation breakage also weren't factored. Everyone provided complete personal information and also their consent to have MRI scanning, surgery, or to participate in the study.

#### 5.3 Implant Complications

Infectious but also hemorrhage common especially in the post problems. Ligamentous stiffness, implantation dislocation, and liquid leakage are some of the most common long-term problems. The Food and Drug Administration (FDA) suggested that people who have flexible plastic implants have an MRI 3 years following buying a new implantation and then every 2 years afterwards when [47]. The expense among these monitoring exams, meanwhile, was quite significant over the course of a particular timeframe.

#### 5.4 Infection

Diseases are a major risk associated with skin implantation. Up to 2.9 % of individuals get a transfer of bacteria following cosmetic aesthetic procedure, with a prevalence of 1–53 % following mammary reconstruction surgery. The % of people manifest significant nipple discomfort, edoema, and erythema in the early stages of recovery [48]. The hematoma might be seen on an ultrasound as an abnormal hypoechoic fluid retention with interior detritus. Dermal enlargement, edoema, and multifocal augmentation are almost all MRI abnormalities that point to implantation inflammation. Complicated flow accumulation around the implantation might be detected.

#### 6. Hematoma

The hematoma seems to be a fluid - filled sac even out beyond coronary arteries which was commonly described as a sample of blood without of capillaries. Hematomas were mostly usually formed by a damage to a circulation vessel's wall, which causes blood to flow out of the artery and into the surrounding structures. A damage to every kind of blood vessel may cause a hematoma (artery, vein, or small capillary). A hematoma is often defined as leaking that has dried, while a hemorrhage is defined as continuous. hemorrhaging. Hematoma is a common symptom that several individuals face however at stage of life. Hematomas appear like purple blotches in multiple lengths beneath its epidermis or on the fingernails. Bruising is another term for bruising on the epidermis [49-50]. Hematomas might occur deeper within the organ, wherever abnormalities will think that an item not noticeable. Hematomas might indeed create a bump or tumor which could be felt. Hematomas were frequently given names depending on where they are found. Here are a few case studies:

**Subdural hematoma**: A hematoma would be a blood clot between cerebral cortex and the membrane of something like the skull.

- **Spinal epidural hematoma:** a hematoma seen within spinal discs and also the spine cord's outer covering
- Intracranial epidural hematoma: a hematoma seen within cranium as well as the brain's outer layer
- **Subungual hematoma:** Underneath the fingernail, there is a hematoma.
- Intra-abdominal, peritoneal, or retroperitoneal hematoma: A hematoma is a blood clot that forms within the uterine wall.
- **Ear or aural hematoma:** a hematoma here as between the eardrum bones and the epidermis that surrounds it
- **Splenic hematoma:** a hemorrhage between both the ear cartilage with this same underlying tissue: a hematoma inside the spleen and the surrounding skin

As even the bleeding material gets cleared and thus the vasculature wall is restored through the body's natural healing systems, many hemangiomas resolve voluntarily throughout time. Intraoperatively extracting or draining the liquid in a hematoma might well be essential in certain cases, depending on the indications or placement of the hematoma. A hematoma inside the organ is known as a hepatic hematoma.

#### 7. Contracture of the capsule

A cell capsules develops together around mammary implants after that's in position. Everything that the system detects as alien produces a protecting capsule similar to this. The tissues capsules are normally flexible or somewhat stiff, unobtrusive, and aids in the retention of the implantation [51-52]. An abnormally rigid and thick cellular encapsulation occurs in certain individuals. The implants are squeezed like the

capsules closes surrounding that. Capsular constriction is a disorder that causes persistent discomfort and changes the contour of something like the nipple, as well as causing the breasts to actually rise just on breast.

### 7.1 Methods for correcting capsular contracture surgical procedure

- Capsular rigidity may be treated in a variety of ways, including:
- Capsulectomy: Our surgery removes the current implantation as well as the connective tissue capsules during one capsulectomy and replace it with a new implanted encased in a layer of epidermal polymeric connective (a skin substitute made mostly of collagen). The epidermal matrix composite acts as an additional level for protection, and indeed the organism would develop a damaged tissue barrier around that one.
- Open capsulotomy: Your cosmetic surgeon would consider cutting up this same tissue bubble surrounding the implantation by constantly making surgeries and perhaps eliminate portions of something like the capsules during such open capsulotomy[53]. The idea is to have the container bust open, allowing the implanted could travel about something relatively freely. Your physician may also withdraw your old implantation and replacing one of those in certain situations.
- Autologous reconstruction: Your cosmetic doctor would make your implantation and rebuild your chest using material from yet different parts of the physique, including your abdomen or thighs, while in an allograft rebuild [54-55]. Because a muscle capsule does not develop around with a membrane, the method reduces the possibility of capsules contraction. Allogenic rebuilding, on the other hand, seems to be a more difficult procedure with a lengthier recovery period than like a capsulectomy or open capsulotomy.

#### 7.2 Rupture of the augmentation

The exterior plastic covering for any and all kinds of butt implants has the propensity to break, causing a rip or perforation. A reservoir on a saltwater transplant may potentially malfunction, creating a spill. The likelihood of having implanted rupturing or leaking rises with period.

## 7.3 Reconstructive surgery rupture reasons, symptoms, or effects

Transplant breakage may occur as the result of something like the implant's natural age, damage from a vehicle collision, syringe penetration throughout a diagnostic, as well as other circumstances. These investigations looked at data from implanted firms Mentor or Allergan and showed that 51 to 64 % of elastomer implantation perforation were caused by operating instrument degradation during the initial implanted treatment [56]. When a saltwater implantation breaches or rather its valve malfunctions, the saltwater seeps out fast — usually within few more days — and the nipple appears slightly flattened, so you realize it's broken right away. Your body absorbs the seawater.

Since this gelatin comes out much more quickly whenever a rubber implantation restriction endonuclease since it is larger, this could give you more time to notice that now the implants had burst, and you might even not notice it whatsoever. This silica fluid is not taken by the human body.

Even when hip puncture develops, most liquefied flexible plastic implanted marketed inside the United States before to 1992 were greater prone to spill outside the early wound capsules that surrounds the implanted. The hydrogel fluid has this potential to migrate to certain other area of the body, including lymphatic system and organs [57]. Using plastic may lead the cells to make additional damaged tissue, which could be painful or result in a deformed chest form. Silica granulation tissue are masses that may occur in the forearm, underarm, breast region, or elsewhere abdomen for rare circumstances. Saline transplants marketed in the United States began to have stronger casings with a far more cohesive liquid filling in 2006. Whenever these implantations burst, a rip throughout the shell (also known as a "silicone break") occurs, compromising the implant's form but also look.

Modifications in mammography proportions, along with growing discomfort, stiffness, or inflammation more than a predefined timeframe, are all indicators that your plastic implantation had burst. Ligamentous stiffness may also be caused by a breach. "Silent rupture" refers to a rubber implantation breakage that really has no perceptible effects.

### 7.4 Breast implant rupture is detected using a scanning procedure.

A FDA advises recommended patients who have cosmetic operations procedures undergo MRI monitoring for "silent rupture" three years after the first operation and that each two years afterwards. This might be important to negotiate with the physician's surgery to go and get healthcare health coverage that would cover anything. Having your medical professional inspect their implantation should your suspect it has burst at every point. The sonography or MRI may be used to assess not just whether an implantation is draining [58-59]. First highest efficient radiological system with such an objective was an MRI (with technology built particularly at scanning the mammary). Nevertheless, just like any echocardiogram, there really is always chance the findings won't being correct - the burst might not start showing up with just the MRI, and maybe an undamaged implantation might seem damaged. Graphics Individuals coming to our medical centers with a radiographic diagnostic of probable reconstructive surgery rupture were considered in our research 221 prostheses were examined. Many individuals had a radiographic imaging evaluation for something like a range of reasons, including instructions,

severe pain, distortion or erythema due to trauma, or edema. Both US and MRI exams was carried out somewhere in separate materials that are needed facilities and reviewed by a physician having competence in digital mammography that had no foreknowledge of the outcomes of either modality and was masked to surgery outcomes [60-61]. The materials which are needed evaluation yielded the following findings about the durability of the prosthetic limbs: – a healthy implantation is one for which the shells is intact and there are no evidence of prosthesis separation – a healthy implantation is that something in which casing was intact even though there are none indications of prosthesis breach – a healthy implanted is one in which the artificial contouring appeared changed inside the presence of histopathologic indications of postoperative leakage, it must have been thought that the replacement had ruptured. - severe replacement fracture whenever the shell indicated a lack of cohesion due to fluid leakage again from implanted [62]. This categorization (augmentation puncture) was splatted into intraarticular bursting (whenever the mound has been contained within the ligamentum), extra medullary puncture (whenever the sealant had been prevalent just outside of the ligamentum inside this nearby tissues), but rather intraextracapsular explode (whenever the sealant would have been prevalent from outside ligamentum throughout the breast tissues) (when there were both together).

#### 7.5 Surgery to repair a ruptured breast implant

A fluid or synthetic dispersed phase implantation should indeed be resected if it had burst. In other circumstances, professional surgical team may also eliminate the granulation tissue encapsulation that surrounds the implantation, or simply rip it apart with minor incision. Although if just one or their synthetic tittles had ruptured, your dermatologists would almost certainly advise that to ignore both of them [63-64]. The reconstructive doctor would make the silicone which had spilled outside the container if you've had a rubber implantation which had spilled further than the capsules usually if you've decided that you want new implants, your surgeon can insert them during the same surgery. In some cases, your surgeon may recommend that you switch to a different type of implant.

Perhaps of gaining fresh implantation, patients might get the produce strong) replaced using a sheet of material obtained from this other area of the body ("allogenic reconstructive"). You didn't have to worry about a potential breach or most of the various issues that may occur without implantation if you get a homologous restoration [65]. Patient derived restoration, on the other hand, entails a more difficult, thing procedure with a prolonged recovery phase.

#### 7.6 Intracapsular rupture

Illustrates the steps of a selection and administration mechanism. A material that are needed examination may be performed for a variety of purposes, including the emergence of complaints following a shock, a healthy registration in untreated individuals, the development of mammary inequality, instance its appearance of certain other signals only at mammary region, including edoema or erythema [66-67]. At such a routine obey examination, silent individuals have often been identified having probable burst by ultrasonography. Individuals experiencing complaints or who had been in a car accident were given an MRI very away. That testing should always be reinforced using yet additional materials that are needed examination if that does not establish a genuine fracture. Reconstructive correction operations will indeed be required if indeed the fracture is verified. Honest explanation of both the treatment, including any potential side effects, with the caveat that such ultimate cosmetic outcome may not match objectives. There are certain drawbacks to the existing research [68]. The retrospectively research approach has many drawbacks, including: detailed medical assessments are largely medical professional; all exams just weren't done at the very same radiology facility, because all US but also MRI pictures have not been reviewed by many of the identical reading.

#### 7.7 Extracapsular rupture

Extra medullary ruptures might cause a shift in implanted shape, which could be diagnosed by pathological evaluation or mammograms. Extra medullary ruptured is accompanied by intraarticular burst.

Aneurysmal fracture appears as both a distribution infrastructure of plastic in the mammary and can difficult to detect on rapid turn Magnetic resonance imaging [69-70]. Regeneration from inversions that have been stifled by liquid Extramedullary silicon is frequently detected on Echocardiography imaging. It's still difficult to tell the difference between a protrusion in the ligamentum and a herniation through into the membrane.

### 8. Role of Preoperative MRI based Breast Volumentry for immediate Breast Reconstruction

Another of the major goals of mammary aesthetic and appropriate modification is to restore dimensional equilibrium. Anthropometric measurements, USG, radiography, CT, water content transfer techniques, polymeric techniques, MRI, and multiple mammary area scanning were all documented in literature as techniques for calculating postoperative mammary capacity. Chest volumes and content may be assessed using Computed tomography mammary super thick for preliminary preparation process but also comment obey, as well as determining implantation sizes in individuals who do not have evidence of an already implants. Chest MRI had proven demonstrated to get the strongest link to real mammary size [71]. Using computed tomography, the whole enhanced mammary with both the ellipse implantation in place is delineated. On a symmetrical vertical slice, the chests with the implantation within it are delineated, and indeed the implant's boundaries were highlighted. Following initial labeling among all sections, a software programmed was utilized to calculate the implanted amount and also the overall mammary thickness. Several females who get undergone a biopsy (surgical to eliminate a complete nipple for cure and avoid breast cancer) might having had the form of the chest that was taken reconstructed.

Ladies whom want to having their chests restored may pick from a variety of procedures. Augmentation may be used to reconstruct the chest (saline or silicone). Patient - derived material could also be used to rebuild them (that is, tissue from elsewhere in the body). When it comes surgical reconstructive surgery, both prosthesis and endogenous material were typically employed [72]. Reconstructive surgery operation may be conducted (or begun) at the moment of the mammogram (known as urgent restoration) while following the surgical wounds had mended while chest cancers care had been finished (known or post-mastectomy restructuring) (which is called delayed reconstruction). Restoration might be postponed for months and even decades following a mastectomy.

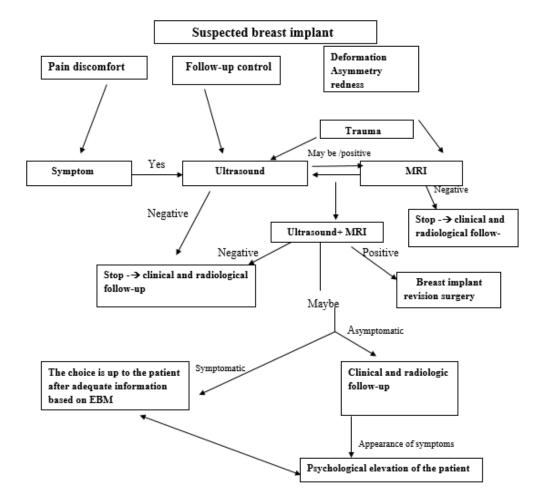

Although both breast and aorta just weren't saved just after surgery, they may be reconstituted as part of a full step of reconstructive surgery. Chest surgically reconstructed often involves operations on the opposite, and symmetrical, nipple to note that the two breasts are the same thickness and form. During a surgery, implantation is put beneath the epidermis or into the chest muscle. (Many mastectomies are done with a procedure known as epidermis surgery, where a large portion of the breast is spared for reconstruction.)

 The physician implants a system called a tissues expansion deep within the skin that's also left just after surgery and beneath the chest muscle during first step of the treatment. Postsurgical, the expansion is capacity

- building with saltwater over regular medical appointments.
- This expansion gets scrapped and replaced with an implantation in the second phase, once the pectoral muscle had loosened and recovered adequately. 2 to 6 following month a mastectomy, the breast tissues were normally suitable for just an implantation.

Under certain situations, the implantation may be inserted in the chest at the very same time as the operation, without the need of a tissue' sexpansion [73]. Acellular dermal framework is progressively being used as a scaffolding or "sling" to supporting tissue extensions and implantation by physicians. Aellular dermal matrices is some kind of netting produced with contributed humans or swine skin which had been disinfected as well as treated to exclude all organisms to prevent resistance and contamination.

#### 8.1 Having an impact on the timing of a breast reconstruction

A requirement for radiotherapy and chemotherapy is such aspect which might influence the timeline of reconstructive surgery. Because treatment might frequently create issues with healing process or infection in rebuilt implants, many ladies might well decide to postpone rebuilding until well after radiotherapy is finished [74]. Nevertheless, because advancements in surgery and radiation techniques, rapid restoration with just an implanted is indeed a viable choice for women who might need radioactive treatment. Following chemo or radiotherapy, allogeneic ti ssue nipple restoration is reserved solely to replace the broken mammary and muscle tissues with normal tissues from somewhere in the system. The kind of breast cancer can also a concern. Surgical excision is frequently very through in females who have inflamed malignancy [75]. As a result, rapid rebuilding could be extremely difficult, thus restoration might well be postponed either until supplemental treatment is completed.

Although if someone qualifies for rapid restoration, a patient could choose for postponed restructuring. Some people, for example, choose to wait until they've healed following their surgery and therapeutic interventions before deciding on a reconstructive option. Exterior mammary prosthesis, often known as nipple shapes, may be used by females who postpone reconstructing (or opt not to have it done in anyway).

#### 9. Conclusions

The risk of implantation permeability increases as the insertion lasts longer. Using multiple perspective, physicians must be capable of recognizing the typical look of frequently utilized prostheses. The function of MRI in the assessment of breast augmentation is to assess implanted durability as well as to identify malignancy (especially in women with oncoplastic reconstructive surgery). Traditional mammary scanners, particularly ultrasound, are still effective for determining surgical intervention. Due to the obvious familiarized of both the implantation, mammograms might events associated arthroscopic burst, that really is common but frequently medically quiet. Whenever intermittent hyperechoic streaks inside hydrogel ("stepladder sign") are identified, the resolution of echocardiography was increased. Extra medullary burst is strongly linked to post - operative hyper density on mammograms as well as the ultra-sonographic "snowstorm sign." Again, for overwhelming majority of people, ultrasonography is highly advised before to mammary enhancement. It will mostly be following the very same protocol as standard routine mammograms, namely, radiography accompanied by ultrasonography if required. Observations that do not need urgent diagnosis or treatment must indeed be properly noted. Radiology is required during breast enhancement; however, ultrasonography is indeed the preferred approach due to morphology and practical considerations. Both reasoning leads the adopt of healthful young enhanced breast tissue: identification of problems (mostly breakage) and preventative care. The current method of selection for the latter was ultrasonic inspection, while radiography is required for monitoring and treatment in enhanced chests. Intervention's examinations in enhanced chests ought to be done the same way as they are in nonaugmented implants. Use of MRI inside the assessment of mammary augmentation individuals could be on the rise, although it is still debatable. To further identify its exact result and apply scientific proof recommendations, observational studies using strong implementation of quality management would be necessary; nonetheless, ultrasound imaging and mammograms currently offer a highly adequate foundation.

#### References

- Hölmich L.R., Friis S., Fryzek J.P., et al. Incidence of silicone breast implant rupture. Arch Surg. 2003 Jul; 138: 801-806
- [2] Seigle-Murandi F., Lefebvre F., Bruant-Rodier C., Bodin F., Incidence of breast implant rupture in a 12-year retrospective cohort: evidence of quality discrepancy depending on the range. J Plast Reconstr Aesthet Surg. 2017 Jan: 70: 42-46
- [3] Handel N., Garcia M.E., Wixtrom R., Breast implant rupture: causes, incidence, clinical impact, and management. *Plast Reconstr Surg.* 2013 Nov; 132: 1128-1137
- [4] Collis N., Sharpe D.T., Recurrence of subglandular breast implant capsular contracture: anterior versus total capsulectomy. *Plast Reconstr* Surg. 2000; 106: 792-797
- [5] Dowden R.V., Detection of gel implant rupture: a clinical test. *Plast Reconstr Surg.* 1993; 91: 548-550
- [6] DeAngelis G.A., de Lange E.E., Miller L.R., Morgan R.F., MR imaging of breast implants. *Radiographics*. 1994; 14: 783-794
- [7] Hölmich L.R., Kjøller K., Vejborg I., et al., Prevalence of silicone breast implant rupture among Danish women. *Plast Reconstr Surg.* 2001; 108: 848-858
- [8] Colombo G., Ruvolo V., Stifanese R., Perillo M., Garlaschi A., Prosthetic breast implant rupture: imaging–pictorial essay. *Aesthet Plast Surg.* 2011; 35: 891-900
- [9] Von Elm E., Altman D.G., Egger M., et al., The Strengthening the Reporting of Observational Studies in Epidemiology (STROBE) statement: guidelines for reporting observational studies. *Int J Surg.* 2014 Dec; 12: 1495-1499
- [10] Bossuyt P.M., Cohen J.F., Gatsonis C.A., et al., STARD 2015: updated reporting guidelines for all diagnostic accuracy studies. *Ann Transl Med*. 2016 Feb; 4: 85
- [11] Medot M., Landis G., McGregor C., et al., Effects of capsular contracture on ultrasonic screening for silicone gel breast implant rupture. *Ann Plast Surg.* 1997; 39: 337-341
- [12] Topping A., George C., Wilson G., Appropriateness of MRI scanning in the detection of ruptured implants used for breast reconstruction. Br J Plast Surg. 2003 Mar; 56: 186-189
- [13] Cher D.J., Conwell J.A., Mandel J.S., MRI for detecting silicone breast implant rupture: meta-analysis and implications. *Ann Plast Surg.* 2001; 47: 367-380
- [14] Holmich L.R., Fryzek J.P., Kjoller K., et al., The diagnosis of silicone breast-implant rupture: clinical findings compared with findings at magnetic resonance imaging. *Ann Plast Surg.* 2005; 54: 583
- [15] Holmich L.R., Vejborg I., Conrad C., Sletting S., McLaughlin J.K., The diagnosis of breast implant rupture: MRI findings compared with findings at explantation. *Eur J Radiol*. 2005; 53: 213
- [16] Ikeda D.M., Borofsky H.B., Herfkens R.J., Sawyer-Glover A.M., Birdwell R.L., Glover G.H., Silicone breast implant rupture: pitfalls of

- magnetic resonance imaging and relative efficacy of magnetic resonance, mammography, and ultrasound. *Plast Reconstr Surg.* 1999; 104: 2054-2062
- [17] O'Toole M., Caskey C.I., Imaging spectrum of breast implants complications: mammography, ultrasound, and magnetic resonance imaging. Semin Ultrasound CT MR. 2000; 21: 351-361
- [18] Di Benedetto G., Cecchini S., Grassetti L., et al., Comparative study of breast implant rupture using mammography, sonography, and magnetic resonance imaging correlation with surgical findings. *Breast J.* 2008 Nov-Dec: 14: 532-537
- [19] Gorczyca D.P., Sinha S., Ahn C.Y., et al., Silicone breast implants in vivo: MR imaging. *Radiology*. 1992; 185: 407-410
- [20] Berg W.A., Caskey C.I., Hamper U.M., et al., Diagnosing breast implant rupture with MR imaging, US, and mammography. *Radiographics*. 1993; 13: 1323-1336
- [21] Gorczyca D.P., Gorczyca S.M., Gorczyca K.L., The diagnosis of silicone breast implant rupture. *Plast Reconstr Surg.* 2007; 120: 49S-61S
- [22] Scaranelo A.M., Marques A.F., Smialowski E.B., et al., Evaluation of the rupture of silicone breast implants by mammography, ultrasonography and magnetic resonance imaging in asymptomatic patients: correlation with surgical findings. Sao Paulo Med J. 2004 Mar 4: 122: 41-47
- [23] Andersen B., Hawtof D., Alani H., Kapetansky D., The diagnosis of ruptured breast implants. *Plast Reconstr Surg.* 1989; 84: 903-907
- [24] Harris K.M., Ganott M.A., Shestak K.C., Losken H.W., Tobon H., Silicone implant rupture: detection with US. *Radiology*. 1993; 187: 761-768
- [25] Liston J.C., Malata C.M., Varma S., Scott M., Sharpe D.T., The role of ultrasound imaging in the diagnosis of breast implant rupture: a prospective study. *Br J Plast Surg.* 1994; 47: 477-482
- [26] Berg W.A., Caskey C.I., Hamper U.M., et al., Single- and double- lumen silicone breast implant integrity: prospective evaluation of MR and US criteria. *Radiology*. 1995; 197: 45-52
- [27] Paetau A.A., McLaughlin S.A., McNeil R.B., et al., Capsular contracture and possible implant rupture: is magnetic resonance imaging useful?. *Plast Reconstr Surg.* 2010 Mar; 125: 830-835
- [28] McCarthy C.M.1, Pusic A.L., Kerrigan C.L., Silicone breast implants and magnetic resonance imaging screening for rupture: do U.S. Food and Drug Administration Recommendations reflect an evidence-based practice approach to patient care?. Plast Reconstr Surg. 2008 Apr; 121: 1127-1134
- [29] Pateau Destouet JM., Monsees B.S., Oser R.F., Nemecek J.R., Pilgram T.K., Screening mammography in 350 women with breast implants: prevalence and findings of implant complications. AJR Am J Roentgenol. 1992; 159 ([discussion 979–981]): 973-978
- [30] Gorczyca D.P., DeBruhl N.D., Ahn C.Y., et al., Silicone breast implant ruptures in an animal model: comparison of mammography, MR imaging, US, and CT.
- [31] Radiology. 1994; 190: 227-232
- [32] Mennie J.C., Quaba O., Smith M., Quaba A., Diagnosing PIP breast implant failure: a prospective analysis of clinical and ultrasound accuracy. J Plast Reconstr Aesthet Surg. 2015 Apr; 68: 540-545
- [33] Leckenby J., Chana J., Harrison D., et al., Poly Implant Prothèse™ (PIP) experience in the United Kingdom: a prospective cohort study into the accuracy of diagnostic imaging findings in comparison to operative findings of 1029 implants. J Plast Reconstr Aesthet Surg. 2016 Apr; 69: 446-451
- [34] Oulharj S., Pauchot J., Tropet Y., PIP breast implant removal: a study of 828 cases. J Plast Reconstr Aesthet Surg. 2014 Mar. 67: 302-307
- [35] Quaba O., Quaba A., PIP silicone breast implants: rupture rates based on the explantation of 676 implants in a single surgeon series. J Plast Reconstr Aesthet Surg. 2013 Sep; 66: 1182-1187.
- [36] Herborn CU, Marincek B, Erfmann D, Meuli-Simmen C, Wedler V, Bode-Lesniewska B et al (2002) Breast augmentation and reconstructive surgery: MR imaging of implant rupture and malignancy. Eur Radiol 12(9):2198–2206
- [37] Colombo G, Ruvolo V, Stifanese R, Perillo M, Garlaschi A (2011) Prosthetic breast implant rupture: imaging--pictorial essay. Aesthet Plast Surg 35(5):891–900

- [38] Juanpere S, Perez E, Huc O, Motos N, Pont J, Pedraza S (2011) Imaging of breast implants—a pictorial review. Insights Imaging 2(6):653–670
- [39] Amano Y, Aoki R, Kumita S, Kumazaki T (2007) Silicone-selective multishot echo-planar imaging for rapid MRI survey of breast implants. Eur Radiol 17(7):1875–1878
- [40] Middleton MS, McNamara MP Jr (2000) Breast implant classification with MR imaging correlation. Radiographics 20(3), E1
- [41] Yang N, Muradali D (2011) The augmented breast: a pictorial review of the abnormal and unusual. Am J Roentgenol 196(4):W451–W460
- [42] Glynn C, Litherland J (2008) Imaging breast augmentation and reconstruction. Br J Radiol 81(967):587–595
- [43] Brown SL, Middleton MS, Berg WA, Soo MS, Pennello G (2000) Prevalence of rupture of silicone gel breast implants revealed on MR imaging in a population of women in Birmingham, Alabama. Am J Roentgenol 175(4):1057–1064
- [44] Lui CY, Ho CM, Iu PP, Cheung WY, Lam HS, Cheng MS et al (2008) Evaluation of MRI findings after polyacrylamide gel injection for breast augmentation. Am J Roentgenol 191(3):677–688
- [45] Luo SK, Chen GP, Sun ZS, Cheng NX (2011) Our strategy in complication management of augmentation mammaplasty with polyacrylamide hydrogel injection in 235 patients. J Plast Reconstr Aesthet Surg 64(6):731–737
- [46] Cheng NX, Wang YL, Wang JH, Zhang XM, Zhong H (2002) Complications of breast augmentation with injected hydrophilic polyacrylamide gel. Aesthet Plast Surg 26(5):375–382
- [47] Helbich TH, Wunderbaldinger P, Plenk H, Deutinger M, Breitenseher M, Mostbeck GH (1997) The value of MRI in silicone granuloma of the breast. Eur J Radiol 24(2):155–158
- [48] Khong PL, Ho LW, Chan JH, Leong LL (1999) MR imaging of breast paraffinomas. Am J Roentgenol 173(4):929–932
- [49] Kang BJ, Jung JI, Park C, Park WC, Jeon HM, Hahn ST et al (2005) Breast MRI findings after modified radical mastectomy and transverse rectus abdominis myocutaneous flap in patients with breast cancer. J Magn Reson Imaging 21(6):784–791
- [50] Devon RK, Rosen MA, Mies C, Orel SG (2004) Breast reconstruction with a transverse rectus abdominis myocutaneous flap: spectrum of normal and abnormal MR imaging findings. Radiographics 24(5):1287– 1299
- [51] Hedegard W, Niell B, Specht M, Winograd J, Rafferty E (2013) Breast reconstruction with a deep inferior epigastric perforator flap: imaging appearances of the normal flap and common complications. Am J Roentgenol 200(1):W75–W84
- [52] Losken A, Pinell XA, Sikoro K, Yezhelyev MV, Anderson E, Carlson GW (2011) Autologous fat grafting in secondary breast reconstruction. Ann Plast Surg 66(5):518–522
- [53] Missana MC, Laurent I, Barreau L, Balleyguier C (2007) Autologous fat transfer in reconstructive breast surgery: indications, technique and results. Eur J Surg Oncol 33(6):685–690
- [54] Brinton LA, Lubin JH, Burich MC, Colton T, Brown SL, Hoover RN (2000) Breast cancer following augmentation mammoplasty (United States). Cancer Causes Control 11(9):819–827
- [55] Sardanelli F, Boetes C, Borisch B, Decker T, Federico M, Gilbert FJ et al (2010) Magnetic resonance imaging of the breast: recommendations from the EUSOMA working group. Eur J Cancer 46(8):1296–1316
- [56] Brinton LA (2007) The relationship of silicone breast implants and cancer at other sites. Plast Reconstr Surg 120(7 Suppl 1):94S–102S
- [57] Miglioretti DL, Rutter CM, Geller BM, Cutter G, Barlow WE, Rosenberg R et al (2004) Effect of breast augmentation on the accuracy of mammography and cancer characteristics. JAMA 291(4):442–450
- [58] Keech JA Jr, Creech BJ (1997) Anaplastic T-cell lymphoma in proximity to a saline-filled breast implant. Plast Reconstr Surg 100(2):554–555
- [59] Adrada BE, Miranda RN, Rauch GM, Arribas E, Kanagal-Shamanna R, Clemens MW et al (2014) Breast implant-associated anaplastic large cell lymphoma: sensitivity, specificity, and findings of imaging studies in 44 patients. Breast Cancer Res Treat 147(1):1–14
- [60] Gidengil CA, Predmore Z, Mattke S, van Busum K, Kim B (2015) Breast implant-associated anaplastic large cell lymphoma: a systematic review. Plast Reconstr Surg 135(3):713–720
- [61] Munhoz AM, Chala L, Guedes de Melo G, et al. Usefulness of radio frequency identification device in diagnosing rotation of motiva

- smoothsilk implants after augmentation mammoplasty. Plast Reconstr Surg Glob Open 2019;7:e2597.
- [62] Directive 2017/745/EU. Regulation on medical devices European Parliament, Council of the European Union. Available at http://data.europa.eu/eli/reg/2017/745/oj. Accessed April 2017.
- [63] FDA. FDA. (2020, 06 30). Compliance Dates for UDI Requirements. Available at https://www.fda.gov/medical-devices/unique-device-identification-system-udi-system/compliance-dates-udi-requirements. Accessed September 2020.
- [64] Gabel AA, Knowles RC, Weisbrode SE. Horse identification: a field trial using an electronic identification system. J Equine Vet Sci 1988;8:172– 175
- [65] Nelson MT, Brattain KA, Williams JM. Does electronic identification enablement for silicone gel implants impact patient safety? J Surg Open Access 2018;4;1,1–7.2
- [66] Munhoz AM, Chala L, de Melo G, et al. Clinical and MRI evaluation of silicone gel implants with RFIDM traceability system: a prospective controlled cohort study related to safety and image quality in MRI follow-up. Aesthetic Plast Surg. 2021. [E-pub ahead of print.]
- [67] Powell LE, Andersen ES, Nigro LC, et al. Breast implants: a historical review with implications for diagnosis and modern surgical planning. Ann Plast Surg. 2021;87:211–221.

- [68] Rivera JC. A historical view of breast implants: Controversy on silicones and breast implant associated -anaplastic large cell lymphoma. Ann Chir Plast Esthet. 2020;65:1–6.
- [69] Green LA, Karow JA, Toman JE, et al. Review of breast augmentation and reconstruction for the radiologist with emphasis on MRI. Clin Imaging. 2018;47:101–117.
- [70] Azzi AJ, Gornitsky J, Viezel-Mathieu A, et al. The impact of implant location on breast cancer characteristics in previously augmented patients: a systematic literature analysis. J Cancer Prev. 2018;23:93–98.
- [71] Fei X, Li S, Gao S, et al. Application safety evaluation of the radio frequency identification tag under magnetic resonance imaging. Biomed Eng Online. 2014;13:129.
- [72] Nakahara H, Namba K, Watanabe R, et al. A comparison of MR imaging, galactography and ultrasonography in patients with nipple discharge. Breast Cancer 2003; 10:320.
- [73] Mortellaro VE, Marshall J, Harms SE, et al. Breast MR for the evaluation of occult nipple discharge. Am Surg 2008; 74:739.
- [74] Ballesio L, Maggi C, Savelli S, et al. Role of breast magnetic resonance imaging (MRI) in patients with unilateral nipple discharge: preliminary study. Radiol Med 2008; 113:249.
- [75] Tokuda Y, Kuriyama K, Nakamoto A, et al. Evaluation of suspicious nipple discharge by magnetic resonance mammography based on breast imaging reporting and data system magnetic resonance imaging descriptors. J Comput Assist Tomogr 2009; 33:58.

**Cite this article as:** Rasha Saad Mahmood Aldoury, Breast implant imaging by ultrasound and MRI (Magnetic Resonance imaging) International journal of research in engineering and innovation (IJREI), vol 6, issue 2 (2022), 117-131. https://doi.org/10.36037/IJREI.2022.6205